Working Toward Rational and Evidence-Based Treatment of Chronic Subdural Hematoma

Thomas Santarius, MD, PhD, Peter J. Kirkpatrick, FRCS (SN), FMedSci, Angelos G. Kolias, MSc, MRCS, and Peter J. Hutchinson, FRCS (SN), PhD

Chronic subdural hematoma (CSDH) is one of the most common neurosurgical conditions that can usually be treated with relatively simple and effective surgical procedures. It affects primarily the elderly, a rising population worldwide. Together with improved awareness among the medical profession and greater access to modern imaging facilities, the incidence of CSDH is set to rise significantly. Maximization of the efficiency of management of CSDH is therefore a priority. To this end, a review of the findings of clinical and laboratory research underpinning the basis of the modern management of CSDH has been carried out. This review focuses on the pathophysiology and briefly discusses the epidemiology, clinical presentation, and surgical treatments of CSDH, concluding that a one-for-all management strategy is not appropriate. Creating rational bases for the selection of an ideal treatment strategy for an individual patient should be the target. This can be achieved through better understanding of the nature of the condition through systematic basic science research, ascertaining the merits of different surgical techniques in well-designed and rigorously executed clinical trials, using advances in imaging techniques to classify CSDH (a subject not addressed here), and training in and ongoing refinement of clinical acumen and surgical skills of individual surgeons.

Chronic subdural hematoma (CSDH) is one of the most common neurosurgical conditions that can usually be treated with relatively simple and effective surgical procedures. However, its management is not always straightforward. The preferred surgical method continues to attract debate, and the time for an evidence-based approach is now overdue.

CSDHs affect primarily the elderly. According to the 2001 Report of the US Census Bureau, the proportion of people ≥ 65 years of age is expected to double worldwide between 2000 and 2030.¹ A corresponding rise in the incidence of CSDH is expected, particularly with a more active aging population. Improved awareness among the medical profession, together with greater access to modern imaging facilities, has improved the detection of CSDH; hence, the neurosurgical burden from CSDH is set to increase significantly.

Here, we review the findings and highlight the targets of clinical and laboratory research that underpin the basis of the modern management of CSDH. We focus on the pathophysiology and briefly discuss surgical treatments (the latter was comprehensively reviewed by Weigel et al²). The epidemiology and clinical presentation of CSDH are also included because they are important for understanding the nature of CSDH.

ANATOMY: THE SUBDURAL SPACE

CSDHs are found between the dura mater and the arachnoid. Under normal conditions, however, a space or cavity does not exist at the junction between the dura and the arachnoid. Instead, a layer of cells with unique morphological features and a propensity to shear open is found at this point (Figure 1).³⁻⁶ This layer is called the dural border cell (DBC) layer.^{5,6} It is characterized by a relative paucity of tight junctions and enlarged extracellular space containing nonfilamentous, amorphous material. This layer therefore lacks strength and can easily be dissected, for example, by a surgeon during the elevation of dura or blood from shearing of a vein traversing the DBC layer.⁷ The veins are anchored firmly within the arachnoid and the dural layers but less so within the DBC layer. With increasing brain atrophy, the arachnoid is pulled toward the center, whereas the dura remains attached to the skull. The resultant force stretches the DBC layer and veins traversing through it. Only a minor additional force may be required to cause shearing of a vein and leakage of blood that will further dissect the DBC layer, creating a subdural cavity. Indeed, this has been observed in experimental models.8 Similarly, a traumatic tear of the arachnoid can cause a hygroma, which can later transform into a CSDH (see more below).

PATHOPHYSIOLOGY

Although it is likely that CSDHs were treated by ancient civilizations in many parts of the world,⁹⁻¹³ the first medical description of CSDH is probably that of Johannes Wepfer¹⁴ in

Copyright \circledast 2010 by The Congress of Neurological Surgeons 0148-396X

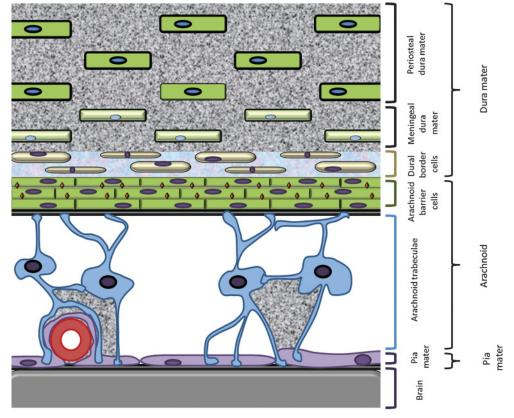

FIGURE 1. Schematic representation of the ultrastructure of the meninges (adapted from Haines et al⁵) The dura mater is composed of fibroblasts and a large amount of collagen. The arachnoid barrier cells are supported by a basement membrane and bound together by numerous tight junctions (red diamonds). The dural border cell layer (light blue) is formed by flattened fibroblasts with no tight junctions and no intercellular collagen. It is therefore a relatively loose layer positioned between the firm dura matter and arachnoid. The subdural space is a potential space that can form within the dural border cell layer.

his *Observationes Anatomicae* published in 1675. Uncertain of its nature, Wepfer described the fluid found in one of his postmortem cases as "serum." In his 1857 article "Das Hämatom der Dura mater," Virchov called CSDH *pachymeningitis haemorrhagica interna*, recognizing both its inflammatory and hemorrhagic elements.¹⁵

In 1914, Trotter¹⁶ suggested the role of trauma to the bridging veins in the pathogenesis of the subdural hemorrhagic cyst, and Yamashima and Friede¹⁷ later demonstrated, using electron microscopic data, that human bridging veins have thin walls of variable thickness, circumferential arrangement of collagen fibers, and a lack of outer reinforcement by arachnoid trabecules, all likely contributory factors to the subdural portion of the vein being more fragile than its subarachnoid portion.

Today, it is widely accepted that CSDHs are a result of the failure of acute subdural hematomas to heal. Indeed, transformation of acute subdural hematoma is observed by neurosurgeons in daily practice, and it has been documented in patients followed up with serial computed tomography.¹⁸ However, in some cases, CSDH seems to have developed from an initial subdural hygroma.¹⁹⁻²⁶ Some authors maintain that, in fact, the majority of CSDHs develop from subdural hygromas rather than acute subdural hematomas.²⁰ Park et al²⁵ studied 145 cases of post-traumatic subdural hygroma of whom 13 developed into CSDH. The proportion of CSDHs arising from hygromas was even higher (6 out of 24) in a series by Yamada et al.²⁷ Kristof

et al²⁸ found β -trace protein in subdural fluid in 90% of CSDHs, and β -trace protein was predictive of recurrence. It is possible that leakage of cerebrospinal fluid into the CSDH, at least in some cases, may play a role in hematoma growth.

Both blood and cerebrospinal fluid are likely to shear open the DBC layer and create a subdural collection. It is possible that hemorrhage from a blood vessel traversing the DBC occurs even in the case of hygroma as the primary

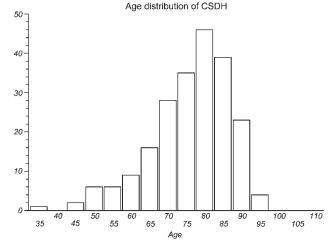

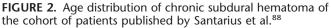

pathology. As in other tissue injuries, this triggers a complex reparatory response that aims to heal the tissues. Whatever the primary insult, it triggers an early inflammatory reaction characterized by proliferation of the DBCs, formation of granulation tissue with collagen fibers, and deposition of macrophages.^{6,29,30} New blood vessels form that supply cellular and noncellular components necessary for tissue remodeling and final healing. It is likely that such a process is successfully completed in many cases, especially in young and healthy patients with nonatrophic brain.^{20,31-33} However, in a proportion of cases, the repair process fails to achieve healing, and CSDH ensues.

The CSDH consists of a subdural fluid surrounded by a membrane arising within the DBC layer.^{29,30} Its visceral part is adjacent to the arachnoid and is relatively thin and avascular.^{29,30} The parietal membrane is composed of multilayered tiers and clusters of cells derived from the DBCs, transfixed by multiple capillaries, with collagen fibrils and elastic fibers between them (Capillaries and collagen fibrils are absent from the normal DBC layer).^{29,30}

What causes CSDH hematoma to enlarge? All surgeons have observed a great variety of subdural fluid types, ranging from bright red liquid through to thick engine oil to light, serous fluid. Similarly, some CSDHs contain a very think parietal membrane, whereas in others the membrane is hardly visible with a naked eye. Therefore, it is likely that multiple factors are responsible for the maintenance and enlargement of CSDH, the relative importance of which varies from case to case.

In 1925, Putnam and Cushing³⁴ proposed rebleeding from thin-walled sinusoidal blood vessels in the outer neomembrane. Since then compelling evidence for repeated hemorrhages as an important cause of for CSDH enlargement has been accumulated. Ito et al³⁵ infused 50 CSDH patients with 51 Cr- labeled erythrocytes and studied their concentration in a fluid obtained during craniotomy performed between 6 and 24 hours later. They estimated that the new hemorrhages accounted on average for 6.7% of the hematoma content. Similarly, in an experimental mouse model of CSDH, Aikawa et al³⁶ observed fresh hemorrhages surrounded by hemosiderin-laden macrophages in the outer membrane. Friede and Schachenmayr²⁹ reported that the loose and irregular deposition of collagen and DBCs provides little mechanical support for the sprouting new capillaries, which are fragile and bleed easily. Yamashita et al³⁷ studied the ultrastructure of the microcapillaries using an electron microscope. They reported that the endothelial cells have numerous large gap junctions $(6-8 \ \mu m)$ and the basement membrane is either thin or absent, rendering the capillaries fragile and susceptible to bleeding. Moreover, erythrocytes and plasma were observed in the gap junctions, providing direct evidence of blood leakage. Murakami et al³⁸ identified high levels of plasma soluble thrombomodulin in the subdural fluid, an indication of an ongoing injury to the sinusoidal capillaries, thus demonstrating another potential mechanism of rebleeding. Thrombomodulin itself can inhibit coagulation by forming a complex with thrombin and activating protein C^{111} .

Under normal circumstances, capillary leaks would be stopped with blood clots. However, subdural and the parietal membrane are awash with profibrinolytic and anticoagulation factors. Indeed, subdural fluid was shown to accelerate fibrinolysis, a finding consistent with the clinical observation of a liquid, nonclotting contents of CSDH.³⁹ High levels of tissue plasminogen activator were measured in the subdural fluid and parietal membrane.^{8,40-44} This enhanced fibrinolytic activity is further documented by the high concentration of fibrin degradation products in both the subdural fluid and the parietal membrane.^{43,45,46} Moreover, Katano et al⁴² have found tissue plasminogen activator to be predictive of recurrence. and Rughani et al47 reported a patient with plasminogen activator inhibitor type I deficiency whose recurrent CSDH healed only after a course of aminocaproic acid. Relative reduction in the concentration of the profibrinolytic agents in the subdural fluid has frequently been used to explain the highly effective therapeutic burr hole drainage. 33,40,48,49

In addition to coagulation factors, the role of inflammatory and growth factors in CSDH has been investigated. High concentrations of vascular endothelial growth factor (VEGF) were found in subdural fluid and high expression of the VEGF receptor subtype 1 (FLT1) in the cells of the parietal membrane.⁵⁰⁻⁵² Hohenstein et al⁵⁰ found a markedly higher level of VEGF mRNA expression in cells floating in the hematoma fluid compared with cells obtained from the outer membrane. Thus, the hematoma fluid itself appears to be a strong promoter of ongoing angiogenesis and hyperpermeability in CSDH rather than a mere reflection of an abnormally high demand for healing-associated angiogenesis. VEGF is also known to increase the permeability of capillaries and thus contribute directly to the increase in the volume of CSDH.

Weigel et al⁵³ analyzed 310 patients, 81 of whom were taking angiotensin-converting enzyme (ACE) as a treatment for hypertension. Hypothesizing that hyperangiogenesis plays an important role in the pathogenesis of CSDH, the authors studied retrospectively the recurrence rate of patients with and without concurrent treatment with ACE inhibitors, agents that had been shown to inhibit angiogenesis.⁵³ Indeed, the recurrence rate was 5% in patients taking and 18% in those not taking ACE inhibitors (P = .003). Moreover, the VEGF content was significantly lower (P = .012) in the hematomas of patients taking than those not taking ACE inhibitors.

High concentrations of various molecules known to play a role in inflammation such as platelet-activating factor, interleukin-6 and -8, and bradykinins have also been found in subdural fluid.⁵⁵⁻⁵⁹ Because of the important role of both inflammation and angiogenesis in CSDH, corticosteroids have been proposed in the management of CSDH. Steroids inhibit tissue plasminogen activator activity⁶⁰ and interleukin-6 and -8, and VEGF expression can be inhibited with corticosteroids.⁶¹⁻⁶³ Despite the fact that corticosteroids are used to treat CSDH, especially if conservative management is adopted, surprisingly few systematic studies of their role in CSDH have been published. Glover and Labadie⁶⁴ have shown that corticosteroids inhibit the growth CSDH membrane. Although the use of steroids in the management of CSDH has been reported.⁶⁵⁻⁷¹ treatment with steroids has never been compared in a meaningful way with no treatment (in the case of nonoperative management). Similarly, we are not aware of a study that provides useful guidance about the role of steroids in surgically treated CSDH. Thus far, the rationale for using steroids has largely been based on theory, and clearly, more research into their treatment of CSDH is warranted.

A once popular explanation for the maintenance and growth of CSDH, the osmotic theory, introduced by Gardner⁷² in 1932 and later modified by Zollinger and Gross,⁷³ was largely abandoned after Weir's^{74,75} 1971 and 1980 publications. The osmotic theory was based on the premise that fluid is attracted into the subdural space along the osmotic gradient created by the breakdown of blood products of the acute hematoma. However, Weir⁷⁴ compared the osmolality of the subdural hematoma fluid, venous blood, and cerebrospinal fluid and found no significant difference between them. Weir⁷⁵ also found no significant difference between oncotic pressures of the fluid from subdural hematoma and venous blood, whereas the oncotic pressure of subdural hygroma was significantly lower. Similarly, Markwalder et al⁴⁸ found that the concentration of proteins in CSDH fluid is similar to that of blood. Recently, Heula et al76 and Sajanti and Majamaa77 found very high concentrations of the propeptides of type I and type III protocollagens in the subdural fluid (relative to their concentrations in serum), suggesting sustained collagen synthesis. These concentrations were similar to those observed in wound fluid during the first few days after a surgical operation.⁷⁸⁻⁸⁰ The authors suggest that the increased synthesis of the components of the extracellular matrix and their deposition in the subdural fluid may lead to the increase in its oncotic pressure.⁷⁷ This notion also seems to be in line with data suggesting that exudation plays an important role in CSDH. Fujisawa et al⁸¹ and Tokmak et al⁸² have observed a significant uptake of ^{99m}Tclabeled human serum albumin into the subdural fluid, thus demonstrating that exudation takes place.

EPIDEMIOLOGY

The age distribution of patients with CSDH varies somewhat between published series, depending on the population from which it is derived. In a series of 2300 patients from Tivandrum, India, by Sambasivan⁸³ (patients treated between 1966 and 1996), the most frequent decade of presentation was 41 to 50 years. Similar to most other published

series,^{84.87} our recently published cohort⁸⁸ was substantially older (Figure 1). CSDH has a strong male preponderance, with a male-to-female ratio approximately 3:1.^{84.87} To the best of our knowledge, a satisfactory explanation of this striking gender difference has not been published, nor has its biological basis been thoroughly investigated.

PRESENTATION

Most commonly, the presentation is subacute or chronic with gait disturbance, mental deterioration, headache, and limb weakness. In 10% to 20% of cases, patients present acutely with depressed level of consciousness. The relative frequency of presenting symptoms varies in different series, depending on the way the symptoms are categorized, the historical and cultural context, and the accuracy with which these were documented (Table 1). History of trauma can usually be elicited in 50% to 70% cases.^{26,86-89}

Numerous articles have listed predisposing factors identified in the studied populations. These are listed in Table 2.

MANAGEMENT

Surgical drainage is well recognized as an effective treatment of CSDH. Drainage can be achieved via craniotomy, burr hole craniostomy (BHC; 5-30 mm in diameter according to Weigel et al²) or twist drill craniostomy (TDC; < 5 mm in diameter). General or local anesthesia can be used, and the procedure can be performed in the operating theater or at bedside. Numerous variations of each technique have been developed and are practiced (see also recent reviews by Weigel et al² and Lega et al.⁹⁰

Burr Hole Craniostomy

Probably the most widely practiced treatment is evacuation via burr holes.^{83,84,86,87,89,91-93} Both the systematic review by Weigel et al² and the decision analysis model based on the previously published data by Lega et al⁹⁰ have identified BHC as the most efficient choice to treat an "uncomplicated" CSDH because it balances a low recurrence rate against morbidity and mortality better than craniotomy and TDC.

Over the last 2 decades, evidence has been emerging that the usage of drains with BHC is associated with lower recurrence rates.^{84,87,89,94-98} In the review by Weigel et al,² the use of drains was endorsed with Type B recommendation. The results of a Monte Carlo simulation in the 2009 article by Lega et al⁹⁰ suggest a trend toward better outcomes with insertion of an in-dwelling drain. Many surgeons remain unconvinced about the role of drains in burr hole evacuation. Results of a survey commissioned by the Society of British Neurological Surgeons in 2006 showed that most neurosurgeons in the United Kingdom and the Republic of Ireland do not use drains most of the time.⁹³ The perceived risk, surgeons' experience of a patient with complications, and insufficient or a perception of insufficient evidence might play a part in their decision.

Country Year	Santarius et al ⁸⁸ England 2009	Mori and Maeda ⁸⁶ Japan 2001	Sambasivan ⁸³ India 1997	Krup and Jans ¹⁴¹ Germany 1995	McKissock et al ¹⁴² England 1960
Average age	77	69	49 ^{<i>a</i>}	65	49 ^{<i>a</i>}
Series size	215	500	2300	212	216
Gait disturbance or falls	54	63			
Mental deterioration	33	25			
Limb weakness	33	59		45	22
Acute confusion	31			18	38
Headache	17	38	15	41	81
Drowsiness or coma	9	17	15	65	47
Speech impairment	6	2		18	6
Nonspecific deterioration	3				
Collapse	1				
Seizures	1	2	12	6	9
Incontinence	1	17			-
Visual disturbance	1		12		13
Vomiting	1	3		11	30
Vertigo				12	6
Strokelike symptoms ^b			29		
Behavioral disturbance ^b			18		

TABLE 1. Presentation of Patients With Chronic Subdural Hematoma

The series were selected arbitrarily to illustrate the presentation of patients with chronic subdural hematoma in different series. Only series with > 200 cases and those with clinical presentations specifically listed were considered.

^aThese series included pediatric cases.

^bNaming and classification of symptoms and signs differed between series. They were made to fit categories used in our recent publication.⁸⁸ Only when this was not possible were the original categories retained.

Recently, we published results of a randomized controlled trial of the use of drains versus no drains after BHC for primary (nonrecurrent) CSDH in adults.⁸⁸ The primary end point was recurrence (reoperation) rate. The secondary outcomes were mortality at 30 days and 6 months and functional status (modified Rankin scale⁹⁹) at discharge and 6 months (Table 3). At 6 months, recurrence occurred in 10 of 108 patients (9.3%) treated with a drain and 26 of 107 (24%) without a drain (P = .003). There was lower mortality in the drain group at both 30 days and at 6 months, although only at 6 months was the difference statistically significant (Table 3). Patients left the hospital in better functional status if they were treated with a drain, and this advantage was maintained at 6 months (Table 3). Medical and surgical complications were much the same between the study groups. In accordance with the previously published studies, the results of this trial provide strong evidence for the use of drains with BHC.

Several groups have demonstrated benefit from intraoperative irrigation.¹⁰⁰⁻¹⁰³ Only Kuroki et al found > 6 times higher recurrence (P = .49) in cases with (5 of 45, 11.1%) than without (1 of 55, 1.8%) irrigation. Conversely, Aoki in a study of TDC (without the use of postoperative drains) found a lower recurrence rate in the cases when intraoperative irrigation was used (1 of 15 versus 7 of 24; P = .096). Collectively, these findings provide little support for the hypothesis that a reduction in the concentration of profibrinolytic factors in the subdural fluid is the basis for the curative effect of the drainage procedure (see above). It has to be pointed out that none of the studies cited here were sufficiently powered to demonstrate such a difference. In contrast, 2 studies in which postoperative continuous irrigation was used showed that it is associated with a lower recurrence rate.^{105,106}

Most surgeons use 2 burr holes, mainly because doing so allows better washout of the subdural cavity. Taussky et al¹⁰⁷ have found higher recurrence rate if 1 rather than 2 burr holes was used. In contrast, in the series by Han et al,¹⁰⁸ the recurrence rate was 1 of 51 (2%) if 1 burr hole and 9 of 129 (7%) if 2 burr holes were used. This difference was not statistically significant (P = .19). Both studies were retrospective series, and a number of factors, including the decision making as to when 1 or 2 burr holes should be drilled, may have been responsible for obtaining such disparate results. If drains are used, it seems to be more advantageous to insert them via frontal burr hole because this technique was found to be associated with lower recurrence.^{109,110}

Craniotomy

Until the mid-1960s, craniotomy was the prevailing technique used to evacuate CSDH.^{111,112} In 1964, Svien and Gelety¹¹² published a series of 69 patients with primary CSDH

Factor	Predisposing to Occurrence (Positive or Negative Association)	Predisposing to Recurrence (Positive or Negative Association)	
Age	All articles	Positive ^{86,94}	
Male sex	All articles	Positive ⁹⁴	
History of head injury	All articles		
History of falls	Positive ^{133,143,144}		
Epilepsy	Positive ¹³³	Positive ¹⁴⁵	
Diabetes mellitus		Negative ¹⁴⁵	
Alcoholism	Positive ^{26,133,146}	Positive ^{147,148}	
Anticoagulation/coagulopathies	Positive ^{133,68,146,147,149,150–154}	Positive ^{26,143}	
		Neutral ^{155,156}	
Antiplatelet agents	Positive ^{33,126,143,149,151,153,157}		
ACE inhibitors	Negative ⁵³	Negative ⁵³	
Low-ICP states	Positive ^{33,158–162}	e	
High density on preoperative CT		Positive ¹⁶³	
Width of hematoma on preoperative CT		Positive ¹⁴⁵	
Midline shift > 5 mm on preoperative CT		Positive ¹⁶⁴	
Multiplicity of hematoma cavities on preoperative CT		Negative ¹⁴⁵	
Homogeneous type on preoperative CT		Negative ¹⁶⁴	
Homogeneous type on preoperative CT		Negative ¹⁶⁵	
Separated type on preoperative CT		Positive ^{56,164,165}	
Evidence of cerebral infarction on preoperative CT		Positive ^{86,166}	
Brain atrophy	Positive ^{48,159,167}	Positive ^{166,168}	
Subdural hygroma	Positive ^{20,21,23,169}		
Poor brain expansion	NA	Positive ^{26,86,89,135,164}	
Thick subdural membrane		Positive ⁸⁹	
Preoperative irrigation		Positive ^{104,170}	
Postoperative irrigation		Negative ¹⁰⁵	
Subtemporal marsupialization		Negative ⁸³	
Placement of subdural drains		Negative ^{84,88,89,94,96–98}	
Placement of subgaleal/subperiosteal drains		Negative ^{87,95}	
Frontal position of drain		Negative ^{109,171}	
Postoperative bed rest		Negative1 ⁴⁰	
		Neutral1 ³⁹	
Postoperative air on CT		110,86,94,148,163,164,168,170,172,173	
High postoperative volume on CT		Positive ¹⁷¹	
Higher GOS at discharge		Positive ¹⁶³	
High levels of β -trace protein in subdural fluid		Positive ²⁸	
High concentration of tPA in subdural fluid		Positive ⁴²	

TABLE 2. Predisposing Factors for the Development and Recurrence of Chronic Subdural Hematoma^a

^{*a*}ACE, angiotensin-converting enzyme; CT, computed tomography; GOS, Glasgow Outcome score; ICP, intracranial pressure; tPA, tissue plasminogen activator. This table lists factors that have been reported in the literature as associated with or predictive of development or recurrence of CSDH. There was a great variation in the quality of evidence for the role of individual factors. Whenever possible, we tried to preserve the original description of each factor. This resulted in a degree of redundancy because some listed factors represent different aspects or merely different description of the same phenomenon (ie, brain atrophy, age, width of hematoma, evidence of infarct on the CT, lack of preoperative or postoperative brain expansion, high postoperative volume on CT).

treated with either craniotomy or BHC. They found that the recurrence rate and functional outcome were better in patients treated with BHC than those who received craniotomy. Although the size of the series is rather small and the study falls short of today's expected methodological rigor, numerous prospective and retrospective case series that followed and 2 meta-analyses have confirmed the findings of Svien and Gekety.^{2,90} Nevertheless, many surgeons use minicraniotomies

as the method of choice for evacuation of CSDH, and good results with the use of craniotomy, in terms of both recurrence and functional outcome, have been reported by a number of teams.^{111,113-115} Craniotomy and BHC have not been compared in an appropriately powered clinical trial. The results of the study by Tanikawa et al¹¹⁶ suggest that hematomas with multilayer structure of hematoma membranes demonstrated by T2*-weighted magnetic resonance imaging are more

TABLE 3. Summary of Results of the Cambridge Chronic	
Subdural Haematoma Trial ⁸⁸	

	Drain Group, n (%)	Nondrain Group, n (%)	Р
Recurrence rate at 6 mo	10/108 (9.3)	26/107 (24)	.003
Mortality at 30 d	4/106 (3.7)	8/105 (7.6)	.191
Mortality at 6 mo	9/105 (8.6)	19/105 (18.1)	.042
Favorable modified Rankin scale at discharge	81/97 (84)	64/95 (67)	.009
Favorable modified Rankin scale at 6 mo	64/76 (84)	60/85 (71)	.040

effectively treated with craniotomy than BHC. Future studies of imaging in the selection of the optimal surgical technique will likely define the role of craniotomy in the management of CSDH. In the meantime, most surgeons would agree with the statement from Markwalder³³ in a 1981 review that craniotomy should be considered in those instances in which the subdural collection reaccumulates, there is solid hematoma, or the brain fails to expand and obliterate the subdural space.

TDC

In a recent paper, Rughani et al¹¹⁷ reviewed the literature concerning TDC. The authors identified 16 articles published in English.^{104,118-132} Weigel et al² have found that although the morbidity and mortality of TDC were similar to those of BHC, the recurrence rate was significantly greater than that of either BHC or craniotomy. The main advantage of TDC, however, is the possibility of performing it at bedside, which may be a consideration as the costs of operating theater time continue to rise.

Conservative Management

Our recent survey found that conservative management is rarely practiced in the United Kingdom and the Republic of Ireland.⁹³ Poorer outcome and prolonged hospital stay associated with conservative management are the main reasons for not pursuing this treatment option more often.¹³³⁻¹³⁶ However, numerous cases of spontaneous resorption have been published,^{137,138} and Delgado-López et al⁶⁷ reported nonsurgical (dexamethasone-based) healing of up to two-thirds of 101 carefully selected CSDHs. Because surgical treatment brings about rapid improvement in patients' clinical condition, overall, operative management is the treatment of choice, and conservative management tends to be reserved for patients who either are asymptomatic or have a high perceived operative risk.

Adjuvant Treatment

Approximately 55% of surgeons in Canada and the British Isles prescribe postoperative bed rest after the evacuation of CSDH.^{91,93} This lack of consensus is consistent with the status of the available evidence. In a randomized trial, Nakajima et al¹³⁹ prospectively divided 46 patients into 2 groups of 23

patients. One group was kept flat for 3 days, and the other was allowed to sit up. The recurrence rates were 14.3% and 16%, respectively, and the difference was not significant. Abouzari et al¹⁴⁰ recently conducted a similar prospective randomized study with a 3-month follow-up and greater statistical power (84 patients). The recurrence rate was 2.3% in the supine group and 19% in the sitting group. There were significant differences in the incidence of atelectasis, pneumonia, bedsores, and deep venous thrombosis between the groups. These data suggest that there is a role for postoperative bed rest, but it is unclear whether the same reduction in risk of recurrence could be obtained with < 3 days of bed rest, as currently practiced by 93% of British and 99% of Canadian neurosurgeons.^{91,93}

The potential role of corticosteroids and ACE inhibitors in the management of CSDH is discussed in the Pathophysiology section.

SUMMARY

Surgical drainage is a relatively safe and effective treatment for CSDH. Class II evidence exists for BHC being the treatment of choice for an uncomplicated primary CSDH. Together with previously published literature, our recent randomized controlled trial provides Class I evidence for the use of a drain with BHC. Craniotomy and TDC also play a role in the management of CSDH, but more clinical research is needed to refine their specific indications. Many other technical variations have been described, but they have largely been driven by tradition, hypotheses, personal or departmental experience, or case series. A similar level of evidence exists for nonsurgical management that, most would agree, is best reserved for patients who either are asymptomatic or have a high perceived operative risk. In addition to steroids, ACE inhibitors may also play a role in the management of CSDH.

A one-for-all management strategy is clearly not appropriate. Creating rational bases for the selection of an ideal treatment strategy for an individual patient should, in our opinion, be one of the targets in the process of improving the management of patients with CSDH. This can be achieved through better understanding of the nature of the condition through systematic basic science research, ascertaining the merits of different surgical techniques in well-designed and rigorously executed clinical trials, using advances in imaging techniques to classify CSDH (a subject not addressed here), and training and ongoing refinement of clinical acumen and surgical skills of individual surgeons.

Disclosure

Dr Hutchinson is supported by an Academy of Medical Sciences/Health Foundation Senior Surgical Scientist Fellowship. The authors have no personal financial or institutional interest in any of the drugs, materials, or devices described in this article.

REFERENCES

- Kinsella K, Velkoff VA. An Aging World: 2001. Washington, DC: US Government Printing Office; 2001. US Census Bureau Series P95/01-1, 9.
- Weigel R, Schmiedek P, Krauss JK. Outcome of contemporary surgery for chronic subdural haematoma: evidence based review [comment]. *J Neurol Neurosurg Psychiatr.* 2003;74(7):937-943.
- Frederickson RG. The subdural space interpreted as a cellular layer of meninges. Anat Rec. 1991;230(1):38-51.
- Haines DE. On the question of a subdural space. *Anat Rec.* 1991;230(1): 3-21.
- 5. Haines DE, Harkey HL, al Mefty O. The ''subdural'' space: a new look at an outdated concept. *Neurosurgery*. 1993;32(1):111-120.
- Sato S, Suzuki J. Ultrastructural observations of the capsule of chronic subdural hematoma in various clinical stages. *J Neurosurg.* 1975;43(5): 569-578.
- Orlin JR, Osen KK, Hovig T. Subdural compartment in pig: a morphologic study with blood and horseradish peroxidase infused subdurally. *Anat Rec.* 1991;230(1):22-37.
- Gennarelli TA, Thibault LE. Biomechanics of acute subdural hematoma. J Trauma. 1982;22:680-686.
- Jozsa LG, Fothi E. Trephined skulls in Hungary [in Hungarian]. Orvostort Kozl. 2007;52(1-2):15-30.
- Marino R Jr, Gonzales-Portillo M. Preconquest Peruvian neurosurgeons: a study of Inca and pre-Columbian trephination and the art of medicine in ancient Peru. *Neurosurgery*. 2000;47(4):940-950.
- Piek J, Lidke G, Terberger T, von Smekal U, Gaab MR. Stone age skull surgery in Mecklenburg-Vorpommern: a systematic study. *Neurosurgery*. 1999;45(1):147-151.
- Stone JL, Miles ML. Skull trepanation among the early Indians of Canada and the United States. *Neurosurgery*. 1990;26(6):1015-1019.
- Velasco-Suarez M, Bautista MJ, Garcia OR, Weinstein PR. Archaeological origins of cranial surgery: trephination in Mexico. *Neurosurgery*. 1992;31(2):313-318.
- Wepfer JJ. Observationes anatomicae ex cadaveribus eorum, quos sustulit apoplexia cum exercitatione de eius loco affecto. Schaffhausen, Switzerland: O.A. Waldkirch; 1675.
- Virchow R. Das hämatom der dura mater. Verh Phys Med Ges Würzburg. 1857;7:134-142.
- Trotter W. Chronic subdural haemorrhage of traumatic origin, and its relation to pachymeningitis haemorrhagica interna. *Br J Neurosurg*. 1914;2:271-291.
- Yamashima T, Friede RL. Why do bridging veins rupture into the virtual subdural space? J Neurol Neurosurg Psychiatr. 1984;47(2):121-127.
- Markwalder TM, Reulen HJ. Influence of neomembranous organisation, cortical expansion and subdural pressure on the post-operative course of chronic subdural haematoma: an analysis of 201 cases. *Acta Neurochir* (Wein). 1986;79(2-4):100-106.
- Koizumi H, Fukamachi A, Wakao T, Tasaki T, Nagaseki Y, Yanai Y. Traumatic subdural hygromas in adults: on the possibility of development of chronic subdural hematoma [author's translation]. *Neurol Med Chir (Tokyo)*. 1981;21(4):397-406.
- Lee KS. Natural history of chronic subdural haematoma. *Brain Inj.* 2004; 18(4):351-358.
- Lee KS, Bae WK, Bae HG, Yun IG. The fate of traumatic subdural hygroma in serial computed tomographic scans. *J Korean Med Sci.* 2000;15(5):560-568.
- Lee KS, Bae WK, Park YT, Yun IG. The pathogenesis and fate of traumatic subdural hygroma. Br J Neurosurg. 1994;8:551-558.
- Lee KS, Bae WK, Yoon SM, Doh JW, Bae HG, Yun IG. Location of the chronic subdural haematoma: role of the gravity and cranial morphology. *Brain Inj.* 2001;15(5):47-52.
- Murata K. Chronic subdural hematoma may be preceded by persistent traumatic subdural effusion. *Neurol Med Chir (Tokyo)*. 1993;33(10):691-696.

- Park CK, Choi KH, Kim MC, Kang JK, Choi CR. Spontaneous evolution of posttraumatic subdural hygroma into chronic subdural haematoma. *Acta Neurochir (Wein)*. 1994;127(1-2):41-47.
- Stroobandt G, Fransen P, Thauvoy C, Menard E. Pathogenetic factors in chronic subdural haematoma and causes of recurrence after drainage. *Acta Neurochir (Wein)*. 1995;137(1-2):6-14.
- Yamada H, Watanabe T, Murata S, et al. Developmental process of chronic subdural collections of fluid based on CT scan findings. *Surg Neurol.* 1980;13(6):441-448.
- Kristof RA, Grimm JM, Stoffel-Wagner B. Cerebrospinal fluid leakage into the subdural space: possible influence on the pathogenesis and recurrence frequency of chronic subdural hematoma and subdural hygroma. *J Neurosurg.* 2008;108(2):275-280.
- 29. Friede RL, Schachenmayr W. The origin of subdural neomembranes, II: fine structural of neomembranes. *Am J Pathol.* 1978;92(1):69-84.
- Schachenmayr W, Friede RL. The origin of subdural neomembranes, I: fine structure of the dura-arachnoid interface in man. *Am J Pathol.* 1975; 92(1):53-68.
- Croce MA, Dent DL, Menke PG, et al. Acute subdural hematoma: nonsurgical management of selected patients. *J Trauma*. 1994;36(6): 820-826.
- Dolinskas CA, Zimmerman RA, Bilaniuk LT, Gennarelli TA. Computed tomography of post-traumatic extracerebral hematomas: comparison to pathophysiology and responses to therapy. *J Trauma*. 1979;19(3): 163-169.
- Markwalder TM. Chronic subdural hematomas: a review. J Neurosurg. 1981;54:637-645.
- Putnam TJ, Cuhing H. Chronic subdural haematoma: its pathology, its relation to pachymeningitis haemorrhagica interna and its surgical treatment. *Arch Surg.* 1925;11:329-339.
- 35. Ito H, Yamamoto S, Saito K, Ikeda K, Hisada K. Quantitative estimation of hemorrhage in chronic subdural hematoma using the ⁵¹Cr erythrocyte labeling method. *J Neurosurg.* 1987;66(6):862-864.
- Aikawa H, Suzuki K. Experimental chronic subdural hematoma in mice: gross morphology and light microscopic observations. *J Neurosurg*. 1987;67(5):710-716.
- Yamashima T, Yamamoto S, Friede RL. The role of endothelial gap junctions in the enlargement of chronic subdural hematomas. *J Neurosurg.* 1983;59(2):298-303.
- Murakami H, Hirose Y, Sagoh M, et al. Why do chronic subdural hematomas continue to grow slowly and not coagulate? Role of thrombomodulin in the mechanism. *J Neurosurg*. 2002;96(5):877-884.
- Labadie EL, Glover D. Local alterations of hemostatic-fibrinolytic mechanisms in reforming subdural hematomas. *Neurology*. 1975;25(7): 669-675.
- Fujisawa H, Ito H, Saito K, Ikeda K, Nitta H, Yamashita J. Immunohistochemical localization of tissue-type plasminogen activator in the lining wall of chronic subdural hematoma. *Surg Neurol.* 1991; 35(6):441-445.
- Ito H, Komai T, Yamamoto S. Fibrinolytic enzyme in the lining walls of chronic subdural hematoma. J Neurosurg. 1978;48(2):197-200.
- Katano H, Kamiya K, Mase M, Tanikawa M, Yamada K. Tissue plasminogen activator in chronic subdural hematomas as a predictor of recurrence. *J Neurosurg*. 2006;104(1):79-84.
- Kawakami Y, Chikama M, Tamiya T, Shimamura Y. Coagulation and fibrinolysis in chronic subdural hematoma. *Neurosurgery*. 1989;25(1): 25-29.
- 44. Saito K, Ito H, Hasegawa T, Yamamoto S. Plasmin-alpha 2-plasmin inhibitor complex and alpha 2-plasmin inhibitor in chronic subdural hematoma. J Neurosurg. 1989;70(1):68-72.
- 45. Ito H, Yamamoto S, Komai T, Mizukoshi H. Role of local hyperfibrinolysis in the etiology of chronic subdural hematoma. *J Neurosurg*. 1976;45(1):26-31.

- Nomura S, Kashiwagi S, Fujisawa H, Ito H, Nakamura K. Characterization of local hyperfibrinolysis in chronic subdural hematomas by SDS-PAGE and immunoblot. *J Neurosurg.* 1994;81(6):910-913.
- Rughani AI, Holmes CE, Penar PL. A novel association between a chronic subdural hematoma and a fibrinolytic pathway defect: case report. *Neurosurgery*. 2009;64(6):E1192.
- Markwalder TM, Steinsiepe KF, Rohner M, Reichenbach W, Markwalder H. The course of chronic subdural hematomas after burr-hole craniostomy and closed-system drainage. *J Neurosurg*. 1981;55(3):390-396.
- 49. Suzuki M, Kudo A, Kitakami A, et al. Local hypercoagulative activity precedes hyperfibrinolytic activity in the subdural space during development of chronic subdural haematoma from subdural effusion. *Acta Neurochir (Wien)*. 1998;140(3):261-265.
- Hohenstein A, Erber R, Schilling L, Weigel R. Increased mRNA expression of VEGF within the hematoma and imbalance of angiopoietin-1 and -2 mRNA within the neomembranes of chronic subdural hematoma. *J Neurotrauma*. 2005;22(5):518-528.
- Suzuki K, Takano S, Nose T, Doi M, Ohashi N. Increased concentration of vascular endothelial growth factor (VEGF) in chronic subdural hematoma. *J Trauma*. 1999;46(3):532-533.
- Weigel R, Schilling L, Schmiedek P. Specific pattern of growth factor distribution in chronic subdural hematoma (CSH): evidence for an angiogenic disease. *Acta Neurochir (Wein)*. 2001;143(8):811-818.
- 53. Weigel R, Hohenstein A, Schlickum L, Weiss C, Schilling L. Angiotensin converting enzyme inhibition for arterial hypertension reduces the risk of recurrence in patients with chronic subdural hematoma possibly by an antiangiogenic mechanism. *Neurosurgery*. 2007;61(4):788-792.
- Merchan JR, Chan B, Kale S, Schnipper LE, Sukhatme VP. In vitro and in vivo induction of antiangiogenic activity by plasminogen activators and captopril. *J Natl Cancer Inst.* 2003;95(5):388-399.
- 55. Feng JF, Jiang JY, Bao YH, Liang YM, Pan YH. Traumatic subdural effusion evolves into chronic subdural hematoma: two stages of the same inflammatory reaction? *Med Hypotheses*. 2008;70(6):1147-1149.
- 56. Frati A, Salvati M, Mainiero F, et al. Inflammation markers and risk factors for recurrence in 35 patients with a posttraumatic chronic subdural hematoma: a prospective study. *J Neurosurg*. 2004;100(1):24-32.
- 57. Hirashima Y, Endo S, Hayashi N, Karasawa K, Nojima S, Takaku A. Platelet-activating factor (PAF) and the formation of chronic subdural haematoma: measurement of plasma PAF levels and anti-PAF immunoglobulin titers. *Acta Neurochir (Wein)*. 1995;137(1-2):15-18.
- Hirashima Y, Kuwayama N, Hamada H, Hayashi N, Endo S. Etizolam, an anti-anxiety agent, attenuates recurrence of chronic subdural hematoma: evaluation by computed tomography. *Neurol Med Chir* (*Tokyo*). 2002;42:53-55.
- Owen WG, Esmon CT. Functional properties of an endothelial cell cofactor for thrombin-catalyzed activation of protein C. *J Biol Chem*. 1981;256(11):5532-5535.
- Coleman PL, Patel PD, Cwikel BJ, Rafferty UM, Sznycer-Laszuk R, Gelehrter TD. Characterization of the dexamethasone-induced inhibitor of plasminogen activator in HTC hepatoma cells. *J Biol Chem.* 1986; 261(9):4352-4357.
- Bao P, Kodra A, Tomic-Canic M, Golinko MS, Ehrlich HP, Brem H. The role of vascular endothelial growth factor in wound healing. *J Surg Res.* 2009;153(2):347-358.
- Gao T, Lin Z, Jin X. Hydrocortisone suppression of the expression of VEGF may relate to toll-like receptor (TLR) 2 and 4. *Curr Eye Res.* 2009;34(9):777-784.
- Liu Z, Yuan X, Luo Y, et al. Evaluating the effects of immunosuppressants on human immunity using cytokine profiles of whole blood. *Cytokine*. 2009;45(2):141-147.
- Glover D, Labadie EL. Physiopathogenesis of subdural hematomas, part 2: inhibition of growth of experimental hematomas with dexamethasone. *J Neurosurg.* 1976;45(4):393-397.

- Bender MB, Christoff N. Nonsurgical treatment of subdural hematomas. Arch Neurol. 1974;31:73-79.
- Decaux O, Cador B, Dufour T, et al. Nonsurgical treatment of chronic subdural hematoma with steroids: two case reports [in French]. *Rev Med Interne*. 2002;23(9):788-791.
- Delgado-Lopez PD, Martin-Velasco V, Castilla-Diez JM, Rodriguez-Salazar A, Galacho-Harriero AM, Fernandez-Arconada O. Dexamethasone treatment in chronic subdural haematoma. *Neurocirugia (Astur)*. 2009;20(4):346-359.
- Drapkin AJ. Chronic subdural hematoma: pathophysiological basis for treatment. Br J Neurosurg. 1991;5(5):467-473.
- Rudiger A, Ronsdorf A, Merlo A, Zimmerli W. Dexamethasone treatment of a patient with large bilateral chronic subdural haematomata. *Swiss Med Weekly*. 2001;131(25-26):387.
- Sun TF, Boet R, Poon WS. Non-surgical primary treatment of chronic subdural haematoma: preliminary results of using dexamethasone. *Br J Neurosurg.* 2005;19(4):327-333
- Victoratos GC, Bligh AS. A more systemic management of subdural hematoma with the aid of CT scan. Surg Neurol. 1981;15(2):158-160.
- Gardner WJ. Traumatic subdural hematoma with particular reference to the latent interval. *Arch Neurol Psychiatr.* 1932;27:847-858.
- Zollinger R, Gross RE. Traumatic subdural hematoma, an explanation of the late onset of pressure symptoms. *JAMA*. 1934;103:245-249.
- Weir B. The osmolality of subdural hematoma fluid. *J Neurosurg*. 1971; 34(4):528-533.
- Weir B. Oncotic pressure of subdural fluids. J Neurosurg. 1980;53(4): 512-515.
- Heula AL, Sajanti J, Majamaa K. Procollagen propeptides in chronic subdural hematoma reveal sustained dural collagen synthesis after head injury. *J Neurol.* 2009;256(1):66-71.
- Sajanti J, Majamaa K. High concentrations of procollagen propeptides in chronic subdural haematoma and effusion. *J Neurol Neurosurg Psychiatr.* 2003;74(4):522-524.
- Haukipuro K. Synthesis of collagen types I and III in reincised wounds in humans. Br J Surg. 1991;78(6):708-712.
- Haukipuro K, Risteli L, Kairaluoma MI, Risteli J. Aminoterminal propeptide of type III procollagen in healing wound in humans. *Ann* Surg. 1987;206(6):752-756.
- Haukipuro K, Risteli L, Kairaluoma MI, Risteli J. Aminoterminal propeptide of type III procollagen in serum during wound healing in human beings. *Surgery*. 1990;107(4):381-388.
- Fujisawa H, Nomura S, Tsuchida E, Ito H. Serum protein exudation in chronic subdural haematomas: a mechanism for haematoma enlargement? *Acta Neurochir (Wien)*. 1998;140(2):161-165.
- Tokmak M, Iplikcioglu AC, Bek S, Gokduman CA, Erdal M. The role of exudation in chronic subdural hematomas. *J Neurosurg*. 2007;107(2): 290-295.
- Sambasivan M. An overview of chronic subdural hematoma: experience with 2300 cases. *Surg Neurol.* 1997;47(5):418-422.
- 84. Lind CR, Lind CJ, Mee EW. Reduction in the number of repeated operations for the treatment of subacute and chronic subdural hematomas by placement of subdural drains. *J Neurosurg.* 2003; 99(1):44-46.
- Mondorf Y, Abu-Owaimer M, Gaab MR, Oertel JM. Chronic subdural hematoma-Craniotomy versus burr hole trepanation. *Br J Neurosurg*. 2009;23(6):612-616.
- Mori K, Maeda M. Surgical treatment of chronic subdural hematoma in 500 consecutive cases: clinical characteristics, surgical outcome, complications, and recurrence rate. *Neurol Med Chir (Tokyo)*. 2001; 41(8):371-381.
- Zumofen D, Regli L, Levivier M, Krayenbuhl N. Chronic subdural hematomas treated by burr hole trepanation and a subperiostal drainage system. *Neurosurgery*. 2009;64(6):1116-1121.

- Santarius T, Kirkpatrick PJ, Ganesan D, et al. Use of drains versus no drains after burr-hole evacuation of chronic subdural haematoma: a randomised controlled trial. *Lancet*. 2009;374(9695):1067-1073.
- Ramachandran R, Hegde T. Chronic subdural hematomas: causes of morbidity and mortality. *Surg Neurol.* 2007;67(4):367-372.
- Lega BC, Danish SF, Malhotra NR, Sonnad SS, Stein SC. Choosing the best operation for chronic subdural hematoma: a decision analysis [published online ahead of print October 30, 2009]. *J Neurosurg*. DOI: 10.3171/2009.9.JNS08825.
- Cenic A, Bhandari M, Reddy K. Management of chronic subdural hematoma: a national survey and literature review. *Can J Neurol Sci.* 2005;32(4):501-506.
- Kotwica Z, Brzezinski J. Chronic subdural haematoma treated by burr holes and closed system drainage: personal experience in 131 patients. *Br J Neurosurg*. 1991;5(5):461-465.
- 93. Santarius T, Lawton R, Kirkpatrick PJ, Hutchinson PJ. The management of primary chronic subdural haematoma: a questionnaire survey of practice in the United Kingdom and the Republic of Ireland. Br J Neurosurg. 2008;22(4):529-534.
- Asano Y, Hasuo M, Takahashi I, Shimosawa S. Recurrent cases of chronic subdural hematoma: its clinical review and serial CT findings [in Japanese]. *No to Shinkei*. 1992;44(9):827-831.
- 95. Gazzeri R, Galarza M, Neroni M, Canova A, Refice GM, Esposito S. Continuous subgaleal suction drainage for the treatment of chronic subdural haematoma. *Acta Neurochir (Wien)*. 2007;149(5):487-493.
- Okada Y, Akai T, Okamoto K, Iida T, Takata H, Iizuka H. A comparative study of the treatment of chronic subdural hematoma: burr hole drainage versus burr hole irrigation. *Surg Neurol.* 2002;57(6):405-409.
- 97. Tsutsumi K, Maeda K, Iijima A, Usui M, Okada Y, Kirino T. The relationship of preoperative magnetic resonance imaging findings and closed system drainage in the recurrence of chronic subdural hematoma [comment]. *J Neurosurg*. 1997;87(6):870-875.
- Wakai S, Hashimoto K, Watanabe N, Inoh S, Ochiai C, Nagai M. Efficacy of closed-system drainage in treating chronic subdural hematoma: a prospective comparative study. *Neurosurgery*. 1990;26(5):771-773.
- Banks JL, Marotta CA. Outcomes validity and reliability of the modified Rankin scale: implications for stroke clinical trials: a literature review and synthesis. *Stroke*. 2007;38(3):1091-1096.
- 100. Gurelik M, Aslan A, Gurelik B, Ozum U, Karadag O, Kars HZ. A safe and effective method for treatment of chronic subdural haematoma. *Can J Neurol Sci.* 2007;34(1):84-87.
- 101. Matsumoto K, Akagi K, Abekura M, et al. Recurrence factors for chronic subdural hematomas after burr-hole craniostomy and closed system drainage. *Neurol Res.* 1999;21(3):277-280.
- 102. Suzuki K, Sugita K, Akai T, Takahata T, Sonobe M, Takahashi S. Treatment of chronic subdural hematoma by closed-system drainage without irrigation. *Surg Neurol.* 1998;50(3):231-234.
- 103. Zakaraia AM, Adnan JS, Haspani MS, Naing NN, Abdullah JM. Outcome of 2 different types of operative techniques practiced for chronic subdural hematoma in Malaysia: an analysis. *Surg Neurol.* 2008; 69(6):608-615.
- 104. Aoki N. Subdural tapping and irrigation for the treatment of chronic subdural hematoma in adults. *Neurosurgery*. 1984;14(5):545-548.
- 105. Hennig R, Kloster R. Burr hole evacuation of chronic subdural haematomas followed by continuous inflow and outflow irrigation. *Acta Neurochir (Wein)*. 1999;141(2):171-176.
- 106. Ram Z, Hadani M, Sahar A, Spiegelmann R. Continuous irrigationdrainage of the subdural space for the treatment of chronic subdural haematoma: a prospective clinical trial. *Acta Neurochir (Wein)*. 1993; 120(1-2):40-43.
- 107. Taussky P, Fandino J, Landolt H. Number of burr holes as independent predictor of postoperative recurrence in chronic subdural haematoma. *Br J Neurosurg.* 2008;22(2):279-282.

- 108. Han HJ, Park CW, Kim EY, Yoo CJ, Kim YB, Kim WK. One vs. two burr hole craniostomy in surgical treatment of chronic subdural hematoma. *J Korean Neurosurg Soc.* 2009;46(2):87-92.
- 109. Nakaguchi H, Tanishima T, Yoshimasu N. Relationship between drainage catheter location and postoperative recurrence of chronic subdural hematoma after burr-hole irrigation and closed-system drainage [comment]. J Neurosurg. 2000;93(5):791-795.
- Oishi M, Toyama M, Tamatani S, Kitazawa T, Saito M. Clinical factors of recurrent chronic subdural hematoma. *Neurol Med Chir (Tokyo)*. 2001;41:382-386.
- Hamilton MG, Frizzell JB, Tranmer BI. Chronic subdural hematoma: the role for craniotomy reevaluated. *Neurosurgery*. 1993;33(1):67-72.
- 112. Svien HJ, Gelety JE. On the surgical management of encapsulated chronic subdural hematoma: a comparison of the results of membranectomy and simple evacuation. *J Neurosurg*. 1964;21:172-177.
- 113. Lee JK, Choi JH, Kim CH, Lee HK, Moon JG. Chronic subdural hematomas: a comparative study of three types of operative procedures. *J Korean Neurosurg Soc.* 2009;46(3):210-214.
- 114. Lee JY, Ebel H, Ernestus RI, Klug N. Various surgical treatments of chronic subdural hematoma and outcome in 172 patients: is membranectomy necessary? *Surg Neurol*. 2004;61(6):523-527.
- 115. Villagrasa J, Prat R, Diaz JF, Comunas F. Analysis of prognostic factors in adults with chronic subdural hematoma [in Spanish]. *Neurologia*. 1998;13(3):120-124.
- 116. Tanikawa M, Mase M, Yamada K, et al. Surgical treatment of chronic subdural hematoma based on intrahematomal membrane structure on MRI. *Acta Neurochir (Wein)*. 2001;143(6):613-618.
- 117. Rughani AI, Lin C, Dumont TM, Penar PL, Horgan MA, Tranmer BI. A case-comparison study of the subdural evacuating port system in treating chronic subdural hematomas [published online ahead of print December 11, 2009]. J Neurosurg. DOI: 10.3171/2009.11.JNS091244.
- Asfora WT, Schwebach L. A modified technique to treat chronic and subacute subdural hematoma: technical note. *Surg Neurol*. 2003;59(4): 329-332.
- Benes L, Eggers F, Alberti O, Bertalanffy H. A new screw catheter kit for the bedside treatment of chronic subdural hematomas. *J Trauma*. 2002;52(3):591-594.
- Camel M, Grubb RL Jr. Treatment of chronic subdural hematoma by twist-drill craniotomy with continuous catheter drainage. *J Neurosurg*. 1986;65(2):183-187.
- Carlton CK, Saunders RL. Twist drill craniostomy and closed system drainage of chronic and subacute subdural hematomas. *Neurosurgery*. 1983;13(2):153-159.
- 122. Horn EM, Feiz-Erfan I, Bristol RE, Spetzler RF, Harrington TR. Bedside twist drill craniostomy for chronic subdural hematoma: a comparative study. *Surg Neurol.* 2006;65(2):150-153.
- Hubschmann OR. Twist drill craniostomy in the treatment of chronic and subacute subdural hematomas in severely ill and elderly patients. *Neurosurgery*. 1980;6(3):233-236.
- 124. Miele VJ, Sadrolhefazi A, Bailes JE. Influence of head position on the effectiveness of twist drill craniostomy for chronic subdural hematoma. *Surg Neurol.* 2005;63(5):420-423.
- 125. Muzii VF, Bistazzoni S, Zalaffi A, Carangelo B, Mariottini A, Palma L. Chronic subdural hematoma: comparison of two surgical techniques: preliminary results of a prospective randomized study. *J Neurosurg Sci.* 2005;49(2):41-46.
- 126. Ramnarayan R, Arulmurugan B, Wilson PM, Nayar R. Twist drill craniostomy with closed drainage for chronic subdural haematoma in the elderly: an effective method. *Clin Neurol Neurosurg*. 2008;110(6):774-778.
- 127. Reinges MH, Hasselberg I, Rohde V, Kuker W, Gilsbach JM. Prospective analysis of bedside percutaneous subdural tapping for the treatment of chronic subdural haematoma in adults. *J Neurol Neurosurg Psychiatr.* 2000;69(1):40-47.

- Rychlicki F, Recchioni MA, Burchianti M, Marcolini P, Messori A, Papo I. Percutaneous twist-drill craniostomy for the treatment of chronic subdural haematoma. *Acta Neurochir (Wein)*. 1991;113(1-2):38-41.
- 129. Smely C, Madlinger A, Scheremet R. Chronic subdural haematoma: a comparison of two different treatment modalities. *Acta Neurochir* (*Wein*). 1997;139(9):818-825.
- 130. Sucu HK, Gokmen M, Ergin A, Bezircioglu H, Gokmen A. Is there a way to avoid surgical complications of twist drill craniostomy for evacuation of a chronic subdural hematoma? *Acta Neurochir (Wien)*. 2007;149(6):597-599.
- Tabaddor K, Shulmon K. Definitive treatment of chronic subdural hematoma by twist-drill craniostomy and closed-system drainage. *J Neurosurg.* 1977;46(2):220-226.
- 132. Williams GR, Baskaya MK, Menendez J, Polin R, Willis B, Nanda A. Burr-hole versus twist-drill drainage for the evacuation of chronic subdural haematoma: a comparison of clinical results. *J Clin Neurosci*. 2001;8(6):551-554.
- 133. Asghar M, Adhiyaman V, Greenway MW, Bhowmick BK, Bates A. Chronic subdural haematoma in the elderly: a North Wales experience. *J R Soc Med.* 2002;95(6):290-292.
- Kurti X, Xhumari A, Petrela M. Bilateral chronic subdural haematomas; surgical or non-surgical treatment. *Acta Neurochir (Wein)*. 1982;62(1-2):87-90.
- Robinson RG. Chronic subdural hematoma: surgical management in 133 patients. J Neurosurg. 1984;61(2):263-268.
- Suzuki J, Takaku A. Nonsurgical treatment of chronic subdural hematoma. J Neurosurg. 1970;33(5):548-553.
- 137. Goksu E, Akyuz M, Ucar T, Kazan S. Spontaneous resolution of a large chronic subdural hematoma: a case report and review of the literature. *Ulus Travma Acil Cerrahi Derg.* 2009;15(1):95-98.
- Lee CH, Kang DH, Hwang SH, Park IS, Jung JM, Han JW. Spontaneous rapid reduction of a large acute subdural hematoma. *J Korean Med Sci.* 2009;24(6):1224-1226.
- 139. Nakajima H, Yasui T, Nishikawa M, Kishi H, Kan M. The role of postoperative patient posture in the recurrence of chronic subdural hematoma: a prospective randomized trial. *Surg Neurol.* 2002;58(6):385-387.
- 140. Abouzari M, Rashidi A, Rezaii J, et al. The role of postoperative patient posture in the recurrence of traumatic chronic subdural hematoma after burr-hole surgery. *Neurosurgery*. 2007;61(4):794-797.
- Krupp WF, Jans PJ. Treatment of chronic subdural haematoma with burrhole craniostomy and closed drainage. Br J Neurosurg. 1995;9(5):619-627.
- 142. McKissock W, Richardson A, Bloom W. Subdural haematoma: a review of 389 cases. *Lancet*. 1960;1:1365-1369.
- 143. Baechli H, Nordmann A, Bucher HC, Gratzl O. Demographics and prevalent risk factors of chronic subdural haematoma: results of a large single-center cohort study. *Neurosurg Rev.* 2004;27(4):263-266.
- 144. Jones S, Kafetz K. A prospective study of chronic subdural haematomas in elderly patients. *Age Ageing*. 1999;28(6):519-521.
- 145. Yamamoto H, Hirashima Y, Hamada H, Hayashi N, Origasa H, Endo S. Independent predictors of recurrence of chronic subdural hematoma: results of multivariate analysis performed using a logistic regression model. *J Neurosurg*. 2003;98(6):1217-1221.
- Busch G, Ramm K. Clinical studies on chronic subdural haematomas in 140 adults [author's translation]. *Neurochirurgia (Stuttg)*. 1980;23(6):224-228.
- 147. Konig SA, Schick U, Dohnert J, Goldammer A, Vitzthum HE. Coagulopathy and outcome in patients with chronic subdural haematoma. *Acta Neurol Scand.* 2003;107(2):110-116.
- 148. Pencalet P. Clinical forms and prognostic factors of chronic subdural hematoma in the adult [in French]. *Neurochirurgie*. 2001;47(5):469-472.
- 149. Dooley DM, Perlmutter I. Spontaneous intracranial hematomas in patients receiving anticoagulation therapy. Surgical treatment. *JAMA*. 1964;187:396-398.
- 150. Edson JR, McArthur JR, Branda RF, McCullough JJ, Chou SN. Successful management of a subdural hematoma in a hemophiliac with an anti-factor VIII antibody. *Blood.* 1973;41(1):113-122.

- Lindvall P, Koskinen LO. Anticoagulants and antiplatelet agents and the risk of development and recurrence of chronic subdural haematomas. *J Clin Neurosci.* 2009;16(10):1287-1290.
- 152. Mattle H, Kohler S, Huber P, Rohner M, Steinsiepe KF. Anticoagulation-related intracranial extracerebral haemorrhage. J Neurol Neurosurg Psychiatr. 1989;52(7):829-837.
- Rust T, Kiemer N, Erasmus A. Chronic subdural haematomas and anticoagulation or anti-thrombotic therapy. J Clin Neurosci. 2006;13(8):823-827.
- 154. Sakho Y, Kabre A, Badiane SB, Ba MC, Gueye M. Chronic subdural hematoma of the adult in Senegal (apropos of 118 cases) [in French]. *Dakar Med.* 1991;36(2):94-104.
- 155. Gonugunta V, Buxton N. Warfarin and chronic subdural haematomas. Br J Neurosurg. 2001;15(6):514-517.
- 156. Ko BS, Lee JK, Seo BR, Moon SJ, Kim JH, Kim SH. Clinical analysis of risk factors related to recurrent chronic subdural hematoma. *J Korean Neurosurg Soc.* 2008;43(1):11-15.
- Reymond MA, Marbet G, Radu EW, Gratzl O. Aspirin as a risk factor for hemorrhage in patients with head injuries. *Neurosurg Rev.* 1992;15(1):21-25.
- Akpek EA, Karaaslan D, Erol E, Caner H, Kayhan Z. Chronic subdural haematoma following caesarean section under spinal anaesthesia. *Anaesth Intensive Care*. 1999;27(2):206-208.
- Aronson SM, Okazaki H. A study of some factors modifying response of cerebral tissue to subdural hematomata. J Neurosurg. 1963;20:89-93.
- 160. Arseni C, Ionescu S, Dinu M. Intracranial hypotension, an etiologic factor of subdural hematoma (chronic subdural hematoma following spinal subarachnoid block anaesthesia). *Rev Roum Neurol.* 1970;7(4):283-286.
- Illingworth RD. Subdural haematoma after the treatment of chronic hydrocephalus by ventriculocaval shunts. *J Neurol Neurosurg Psychiatr.* 1970;33(1):95-99.
- 162. Lavie F, Herve D, Le B, I, Brault JL, Sangla S, de Broucker T. Bilateral intracranial subdural hematoma following lumbar puncture: report of a case [in French]. *Rev Neurol (Paris)*. 1198;154(10):703-705.
- 163. Amirjamshidi A, Abouzari M, Eftekhar B, et al. Outcomes and recurrence rates in chronic subdural haematoma. *Br J Neurosurg*. 2007;21(3):272-275.
- 164. Stanisic M, Lund-Johansen M, Mahesparan R. Treatment of chronic subdural hematoma by burr-hole craniostomy in adults: influence of some factors on postoperative recurrence. *Acta Neurochir (Wien)*. 2005;147(12):1249-1256.
- 165. Nakaguchi H, Tanishima T, Yoshimasu N. Factors in the natural history of chronic subdural hematomas that influence their postoperative recurrence. J Neurosurg. 2001;95(2):256-262.
- 166. Horimoto C, Miyazaki T, Miyazaki H, Kawano M. Clinical study of reaccumulation and persistence of chronic subdural hematoma; setting an Ommaya reservoir [in Japanese]. No Shinkei Geka. 1990;18(6):507-510.
- 167. Doherty DL. Posttraumatic cerebral atrophy as a risk factor for delayed acute subdural hemorrhage. Arch Phys Med Rehabil. 1988;69(7):542-544.
- 168. Abouzari M, Rashidi A, Zandi-Toghani M, Behzadi M, Asadollahi M. Chronic subdural hematoma outcome prediction using logistic regression and an artificial neural network. *Neurosurg Rev.* 2009;32(4):479-484.
- 169. Park SH, Lee SH, Park J, Hwang JH, Hwang SK, Hamm IS. Chronic subdural hematoma preceded by traumatic subdural hygroma. J Clin Neurosci. 2008;15(8):868-872.
- 170. Kuroki T, Katsume M, Harada N, Yamazaki T, Aoki K, Takasu N. Strict closed-system drainage for treating chronic subdural haematoma. *Acta Neurochir (Wein)*. 2001;143(10):1041-1044.
- 171. Shiomi N, Hashimoto N, Tsujino H, Takahashi Y, Murakami M, Mineura K. Relationship of direction of drainage tube and recurrence in chronic subdural hematoma [in Japanese]. *No Shinkei Geka*. 2002;30(8):823-827.
- 172. Merlicco G, Pierangeli E, di Padova PL. Chronic subdural hematomas in adults: prognostic factors: analysis of 70 cases. *Neurosurg Rev.* 1995; 18(4):247-251.
- 173. Shiomi N, Sasajima H, Mineura K: Relationship of postoperative residual air and recurrence in chronic subdural hematoma [in Japanese]. *No Shinkei Geka*. 2001;29(1):39-44.